Choriocapillaris Recovery on OCT Angiography in Acute Posterior Multifocal Placoid Pigment Epitheliopathy



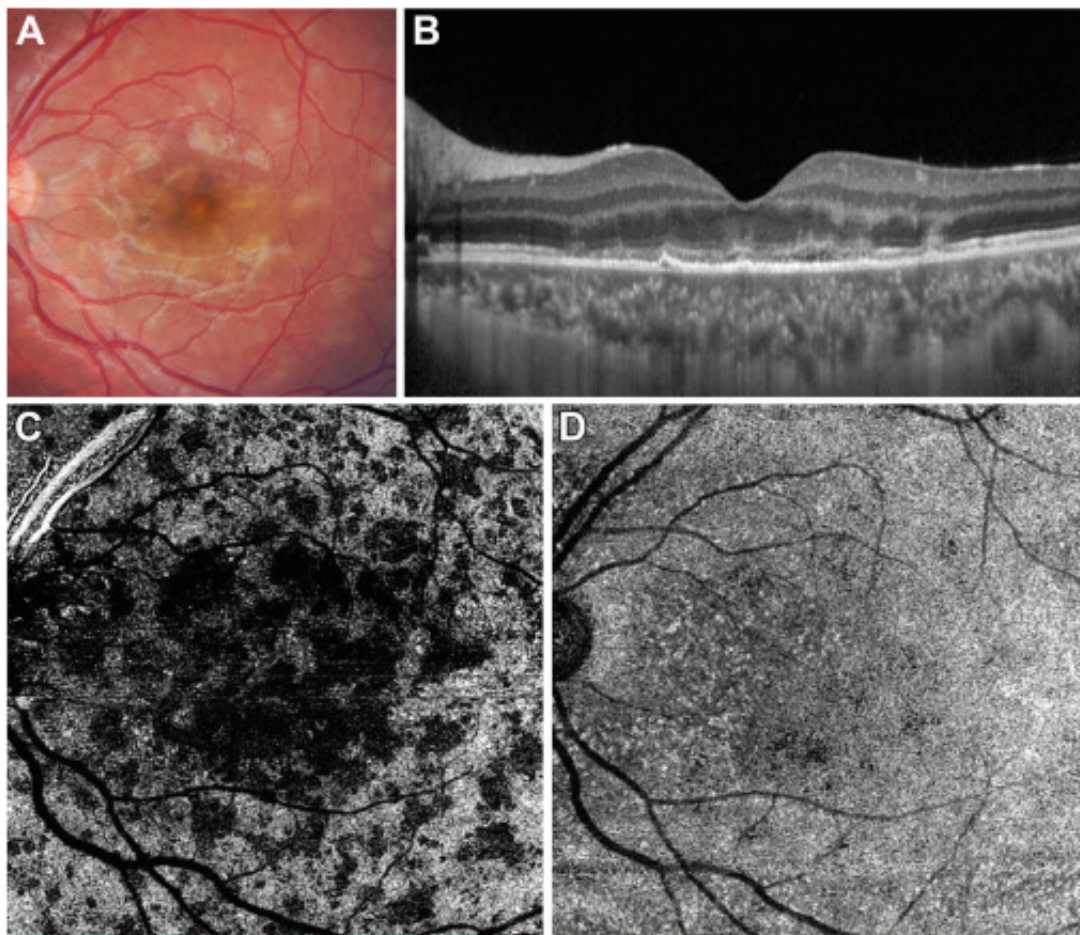

A 20-year-old man presented with bilateral, acute change in vision following a viral illness. Ophthalmoscopy showed multiple creamy yellow-white placoid lesions of the retinal pigment epithelium in the macula (**A**). OCT showed disruption of the retinal pigment epithelium and ellipsoid zone, and the angular sign of Henle fiber layer hyperreflectivity (**B**). Initial OCT angiography segmented at the level of the choriocapillaris

exhibited profound loss of capillary flow signal (**C**). Uveitis laboratory work-up was negative. Observation was advised. After 2 months, visual acuity improved to 20/20 and OCT angiography revealed dramatic choriocapillaris recovery (**D**). (Magnified version of Figure **A-D** is available online at www.aaojournal.org).

Article info

Publication history

Published online: April 27, 2024

Accepted: March 29, 2024

Received in revised form: March 29, 2024

Received: March 29, 2024

Publication stage

In Press Journal Pre-Proof

Footnotes

P.R.: Supported by The Philippe Foundation.

Identification

DOI: <https://doi.org/10.1016/j.opthta.2024.03.027>

Copyright

© 2024 by the American Academy of Ophthalmology

ScienceDirect

[Access this article on ScienceDirect](#)

[View Abstract](#)