Acute Annular Outer Retinopathy in a Patient Aged 29 Years

Hun Young Lim, MD1; Un Chul Park, MD, PhD1; Kunho Bae, MD1



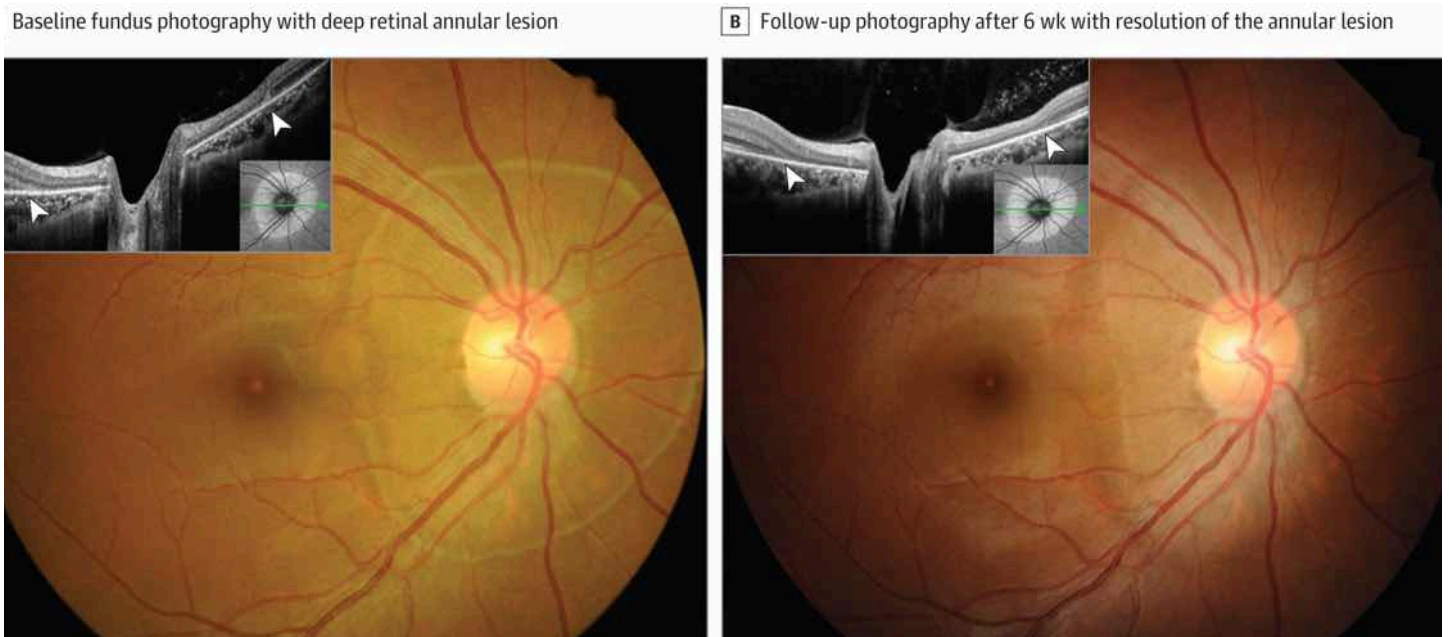

A 29-year-old Korean female presented with visual field defect and photopsia in her right eye that occurred abruptly 5 days before her visit. On examination, her best-corrected visual acuity was 20/20 OU. Fundus examination of the right eye revealed a well-demarcated, yellowish-white, deep retinal annular band surrounding the optic disc (Figure, A). Visual field test showed an enlarged blind spot in her right eye. Autofluorescence imaging showed zonal hyperautofluorescence within a demarcated area, and optical coherence tomography showed disruption of the outer retina (Figure, A, inset arrows). Six weeks later, her symptoms improved, and the annular lesion boundaries disappeared. However, the outer retinal degeneration remained (Figure, B).

