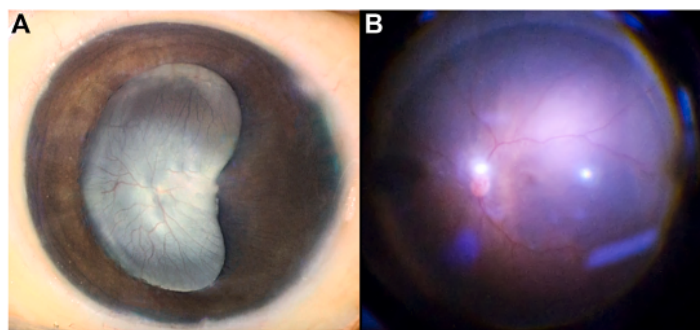




Retina-like Vascular Architecture in Persistent Fetal Vasculature

A 2-month-old boy born at 35 weeks of gestation with suspected Alagille syndrome presented with right-eye leukocoria and a shallow anterior chamber. Examination under anesthesia, followed by immediate surgical intervention, revealed a highly vascularized retrolental membrane exhibiting a striking retina-like vascular pattern on the posterior lens capsule (**A**). The organized blood vessels showed radially oriented branching resembling normal retinal vasculature, while the underlying retina appeared normal (**B**). These findings represent an unusual form of anterior persistent fetal vasculature characterized by remarkably organized vascular architecture. (Magnified version of Figure A-B is available online at www.aaojournal.org).

SHIZUKA TAKAHASHI, MD, PhD¹

SHUNJI KUSAKA, MD, PhD²

¹Department of Ophthalmology, Higashiosaka City Medical Center, Osaka, Japan; ²Department of Ophthalmology, Kindai University Faculty of Medicine, Miharadai, Minami-ku, Sakai, Osaka, Japan